

2014

BREAST SEMINAR SERIES

LÁSZLÓ TABÁR, M.D., F.A.C.R (Hon) Course Director

Professor emeritus of Radiology

and

GILLIAN NEWSTEAD, M.D., F.A.C.R.,

Professor of Radiology

Oct 6-9

**Advanced Course on
Multimodality Detection and
Diagnosis of Breast Diseases**

SCOTTSDALE, AZ

Scottsdale Plaza Hotel

7200 N. Scottsdale Road

Designed for:

Radiologists • Surgeons • Pathologists

Gynecologists • Radiology Technologists

Implications of mammography, MRI, breast ultrasound and
interventional methods in your practice

***This course provides extensive knowledge about diagnostic
breast imaging, differential diagnosis of breast diseases, impli-
cations for management and newest diagnostic technologies***

Four day course: 29 hours of Category I CME credits

Three day course: 21 hours of Category I CME credits

3D image of the breast tissue



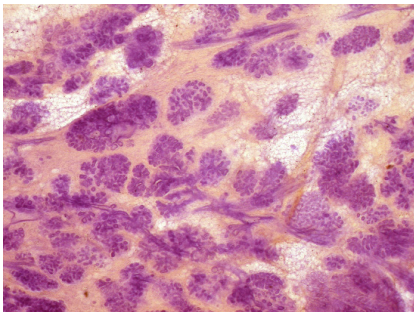

The normal TDLUs have
bud-like acini



NEW!

**10 credit hours of
breast MRI**



2014
BREAST SEMINAR SERIES of MEI

Advanced Course on Multimodality Detection and
Diagnosis of Breast Diseases

László Tabár, M.D., F.A.C.R.(Hon)
Professor emeritus of Radiology
Course Director

FACULTY



László Tabár, M.D., F.A.C.R. (Hon).

Course Director

*Professor emeritus of Radiology,
University of Uppsala School of Medicine,
Department of Mammography, Sweden*



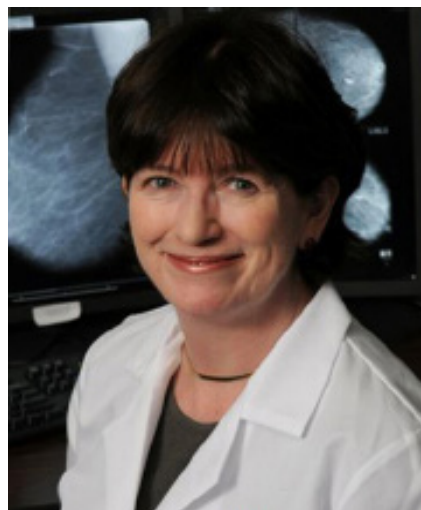

Gillian Newstead, M.D., F.A.C.R.

*Professor of Radiology
University of Chicago Medical Center,
Diagnostic Radiology*



Images from the non-profit Tabar Foundation for Research and Education for Breast Cancer

www.tabarfoundation.org



2014 BREAST SEMINAR SERIES of MEI

Advanced Course on Multimodality Detection and
Diagnosis of Breast Diseases

László Tabár, M.D., F.A.C.R.(Hon)
Professor emeritus of Radiology
Course Director



Mammography Education, Inc. is accredited by the Accreditation Council for Continuing Medical Education to sponsor continuing medical education for physicians. Mammography Education, Inc. designed these medical education activities for a maximum of **29 vs 21 credit hours in Category I** of the Physicians' Recognition Award of the American Medical Association. Each physician should claim only those hours of credit that he / she actually spent in the educational activity.

CREDITS

We would like to thank the sponsors for their support of the teaching seminars of Mammography Education, Inc (list of vendors will be presented at the beginning of the course)



Images from the non-profit Tabar Foundation for Research and Education for Breast Cancer

www.tabarfoundation.org



2014
BREAST SEMINAR SERIES of MEI

Advanced Course on Multimodality Detection and
Diagnosis of Breast Diseases

László Tabár, M.D., F.A.C.R.(Hon)
Professor emeritus of Radiology
Course Director

1st day of the 4-day course Morning lectures between 8:30 AM and 12:00

8:30 INTRODUCTION

8:45 BASIC TECHNIQUES of IMAGE ACQUISITION. REVIEW of BASIC IMAGING REQUISITES and
TIPS TO RECOGNIZE and AVOID ACQUISITION ERRORS - [Newstead G](#)



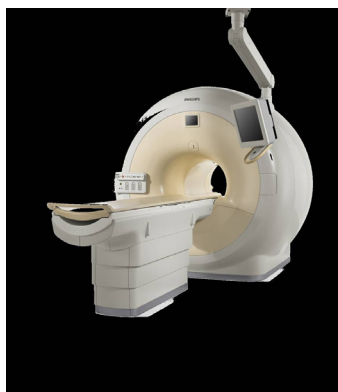

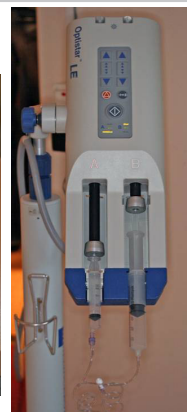

**Breaks at 10:00
and
at 11:00 AM**

10:15 BASICS of IMAGE INTERPRETATION. REVIEW of the MRI PRESENTATION of BENIGN and
MALIGNANT DISEASE with LEXICON DESCRIPTORS - [Newstead G](#)



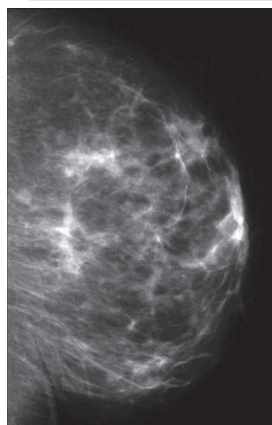

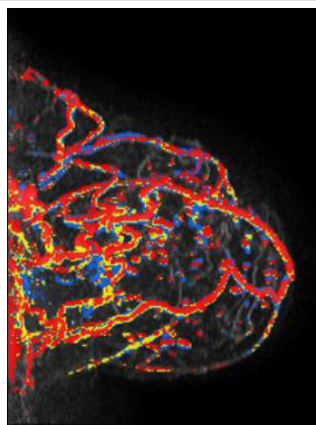

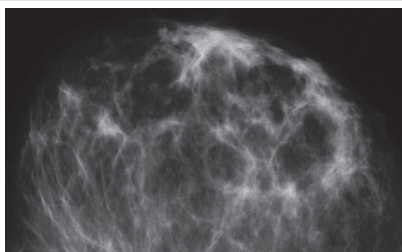

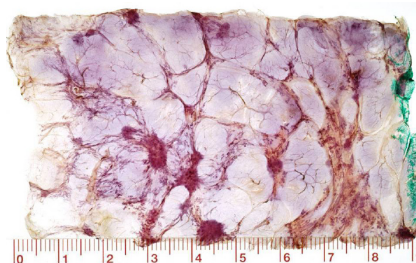

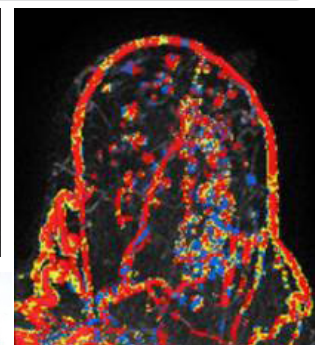

11:15 BREAST MRI READING TECHNIQUE with CASE REVIEW - [Newstead G](#)

12:00 PM - 1:00 PM

Lunch





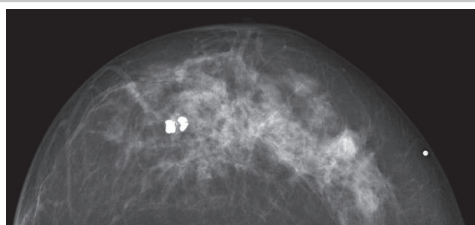

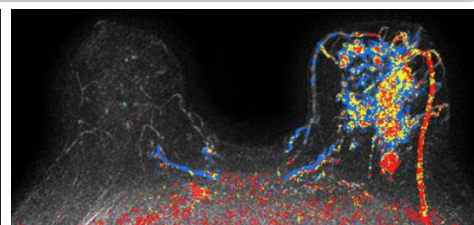

2014
BREAST SEMINAR SERIES of MEI

Advanced Course on Multimodality Detection and
Diagnosis of Breast Diseases

László Tabár, M.D., F.A.C.R.(Hon)
Professor emeritus of Radiology
Course Director

1st day of the 4-day course

Afternoon lectures between 1:00 PM and 5:30 PM

1:00 IMAGING of CARCINOMA *IN SITU* - A CHALLENGE FOR MRI, THE MOST DIFFICULT
DIAGNOSIS - [Newstead G](#)

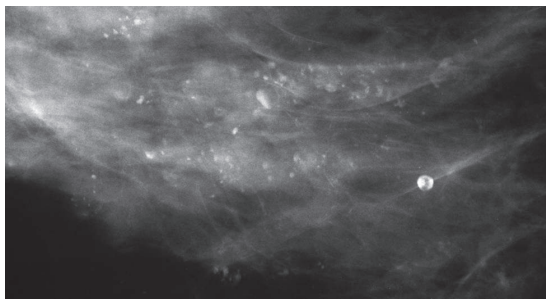

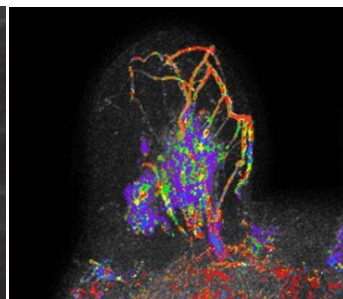

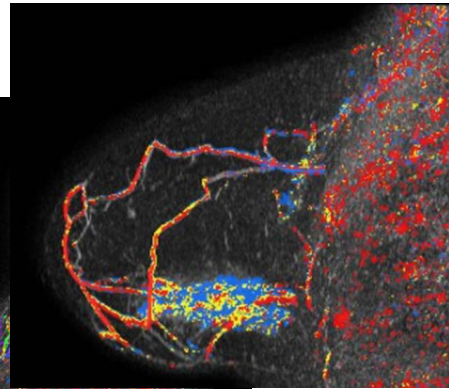

2:15 BREAST MRI as a SURVEILLANCE TOOL; WHAT IS THE EVIDENCE and JUSTIFICATION FOR
SCREENING HIGH RISK WOMEN? DO WE NEED SPECIAL ACQUISITION PROTOCOLS?
- [Newstead G](#)

3:15 CASE REVIEW SESSION - FACULTY - AUDIENCE INTERACTION. ADVANCED IMAGE
INTERPRETATION: HOW TO DETECT and EVALUATE SUBTLE LESIONS? - [Newstead G](#)

4:00 MRI for STAGING BREAST CANCER - [Newstead G](#)

**Breaks at 2:30
and
at 3:45 PM**



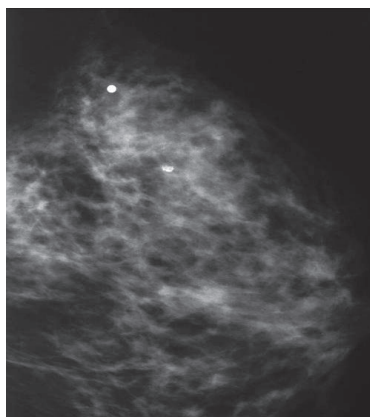

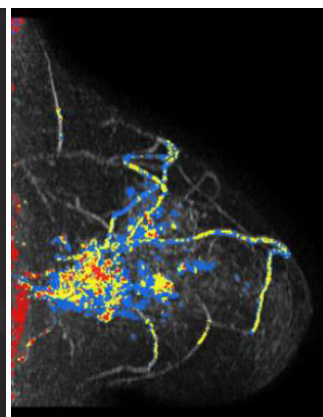

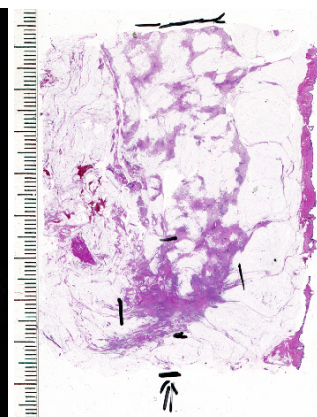

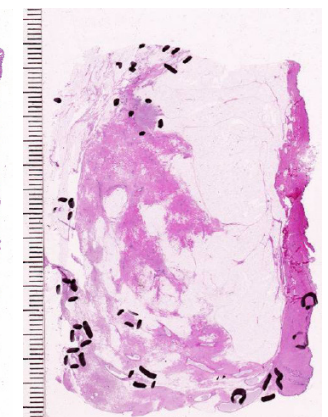

5:30 End of Day 1



2014 BREAST SEMINAR SERIES of MEI

Advanced Course on Multimodality Detection and
Diagnosis of Breast Diseases

László Tabár, M.D., F.A.C.R.(Hon)
Professor emeritus of Radiology
Course Director

1st day of the 3-day course

2nd day of the 4-day course

Morning lectures between 8:30 AM and 12:00

8:30 INTRODUCTION FOLLOWED BY DIDACTIC LECTURES COVERING:

A NEW ERA in the DIAGNOSIS and TREATMENT of BREAST CANCER.
THE ISSUE of UNI- and MULTIFOCALITY - CLINICAL IMPLICATIONS - [Tabar L](#)

THE BASIS FOR EFFICIENT INTERPRETATION OF THE MAMMOGRAPHIC IMAGE - [Tabar L](#)

- Correlative 3-dimensional, subgross anatomy and mammography of the normal breast
- **The problem:** The variable appearance of the normal mammogram.
- **The solution:** classification into structural subtypes, mammographic parenchymal patterns, based on 3D/subgross histologic-mammographic correlation.
- **Result:** Increased confidence in reading a mammogram and finding subtle perceptual abnormalities



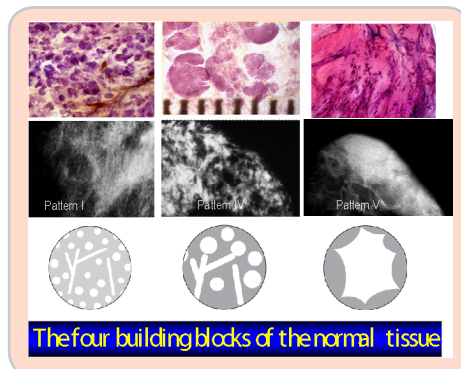

**Breaks at 10:00
and
at 11:00 AM**

MAMMOGRAPHIC PARENCHYMAL PATTERNS - [Tabar L](#).

- Practical implication, problems and solutions. Mammographic patterns and the risk of developing breast cancer. Understanding the mammograms of dense breasts.



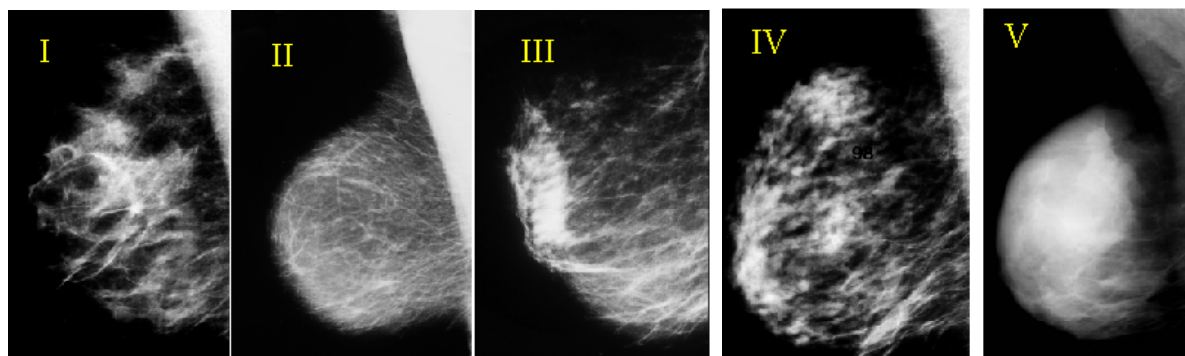

12:00 PM - 1:00 PM Lunch

VI



1st day of the 3-day course

2nd day of the 4-day course

Afternoon lectures between 1:00 AM and 4:30

1:00 INTERACTIVE LECTURE SERIES WILL COVER THE FOLLOWING TOPICS: - [Tabar, L.](#), [Newstead, G.](#)

ALGORITHM FOR CLASSIFYING BREAST DISEASES ACCORDING TO THEIR SITE OF ORIGIN

Breast diseases originating in the major ducts

- **Benign type calcifications** originating in the major ducts
 - a) Secretory disease type calcifications
- **Malignant type calcifications** originating in the major ducts



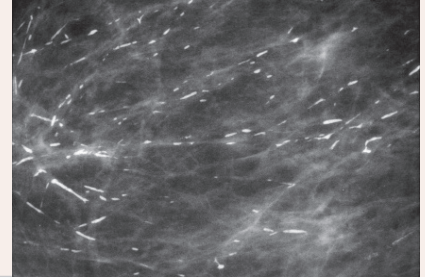

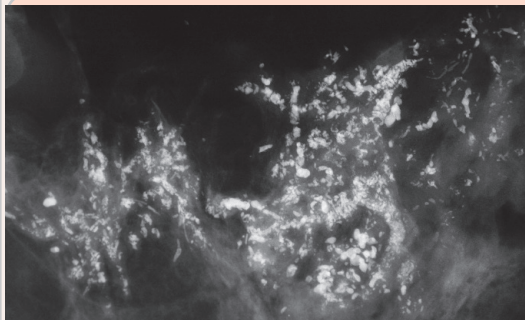

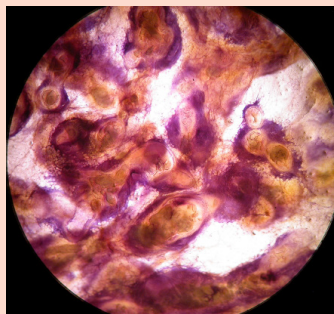

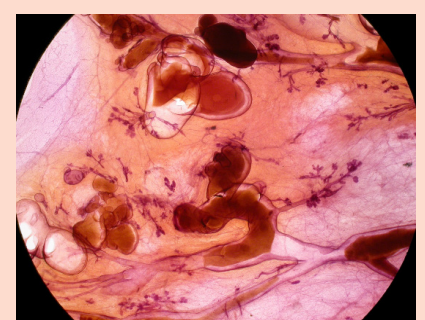

a) Fragmented casting type calcifications



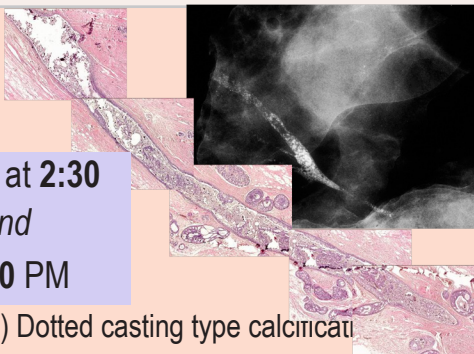

b) Dotted casting type calcifications

* **Four different malignant type calcifications** developing in the major ducts: **a)** fragmented casting type **b)** dotted casting type **c)** skipping stone-like **d)** pearl necklace-like.

* The concept of **neoductgenesis**. Long-term follow-up results. New aspects, correct terminology.

* The role of breast MRI examination in demonstrating the extent of Gr 3 in situ carcinoma.

* Mammographic/3D histologic correlation helping to explain the underlying pathophysiology and outcome.



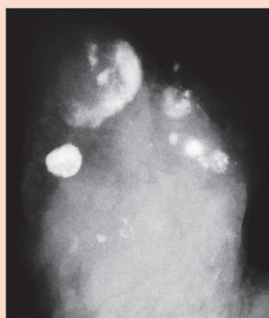

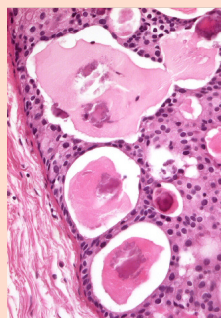

c) Skipping stone-like calcifications



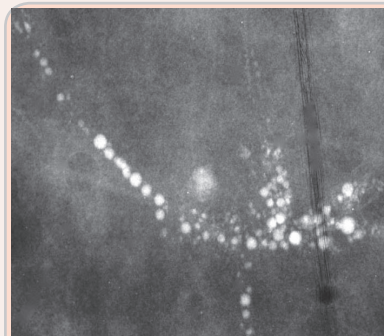

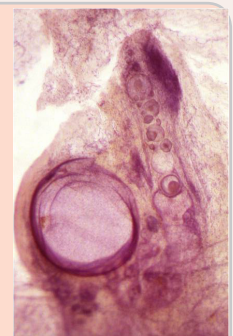

d) Pearl necklace-like calcifications

**Breaks at 2:30
and
at 3:30 PM**

4:30 End of the lectures for the day



2014
BREAST SEMINAR SERIES of MEI

Advanced Course on Multimodality Detection and
Diagnosis of Breast Diseases

László Tabár, M.D., F.A.C.R.(Hon)
Professor emeritus of Radiology
Course Director

3rd day of the 4-day course

2nd day of the 3-day course

Morning lectures between 8:30 AM and 12:00

8:30 ASYMMETRIC DENSITIES ON THE MAMMOGRAM - Tabar, L., Newstead, G..

- Didactic workup of *non-specific asymmetric densities without architectural distortion*
- Didactic workup of *non-specific asymmetric densities with architectural distortion*

ANALYSIS of BENIGN RADIATING STRUCTURES on the mammogram, originating in the ducts

- **Radial scar.** A suggested algorithm for the workup of stellate lesions
- Indications and contraindications of using minimally invasive preoperative diagnostic techniques.

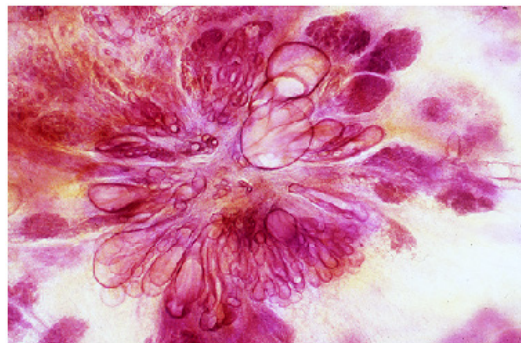

Radial scar

**Breaks at 10:00
and
at 11:00 AM**

ANALYSIS of MALIGNANT LESIONS PRESENTED as RADIATING STRUCTURES on the mammogram. Clinical presentation, mammographic appearance and outcome: Tabar, L., Newstead, G.

- **Invasive lobular carcinoma:** the most deceptive and frequently missed cancer of the breast. The value of ultrasound and MRI in finding and diagnosis invasive lobular cancer subtypes. Case demonstrations
- **Neoductgenesis** cases presenting on the mammogram as architectural distortion
- A suggested algorithm for the workup of lesions with architectural distortion
- Indications and contraindications of using minimally invasive preoperative diagnostic techniques.



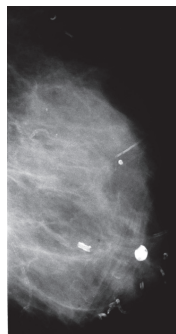

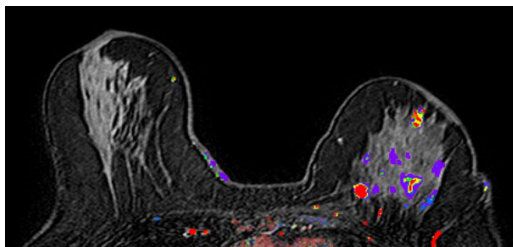

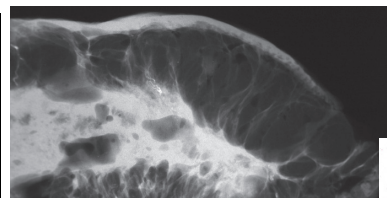

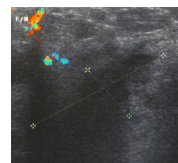

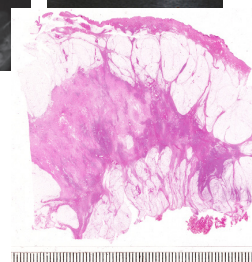

Multimodality workup of a huge invasive lobular carcinoma

12:00 Lunch



3rd day of the 4-day course

2nd day of the 3-day course

Afternoon lectures between 1:00 PM and 5:00 PM

1:00 ALGORITHM FOR CLASSIFYING BREAST DISEASES ACCORDING TO THEIR SITE OF ORIGIN

- **Benign breast diseases originating in the TDLU** and associated with calcifications on the mammogram
 - **Fibrocystic change. Fibroadenoma. Different types of adenosis.** Understanding pathophysiology leading to calcified and non-calcified hyperplastic breast changes.



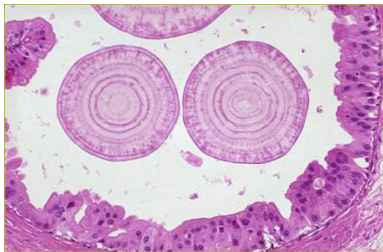

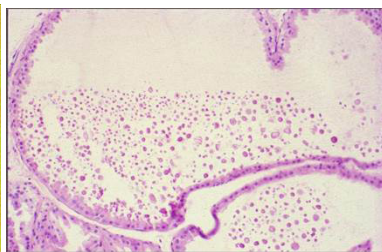

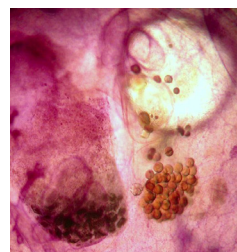

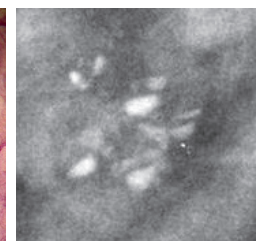

Breaks at 2:30
and
at 3:30 PM

Conventional and 3D histology images of small breast cysts containing sediment of psammoma body-like calcifications, seen as "teacup-like calcifications on the mammogram.

- Detailed analysis of calcifications associated with hyperplastic breast changes Weddellites (A), powdery calcifications (B), pleomorphic calcifications on the mammogram.



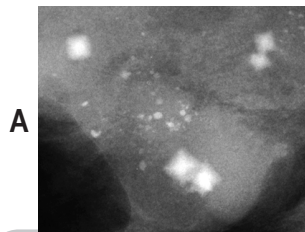

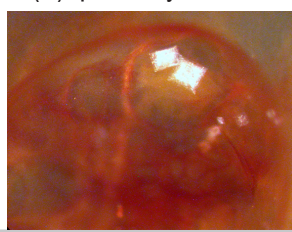

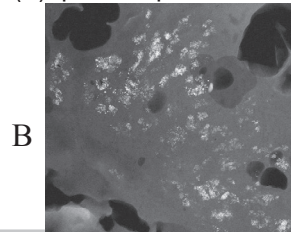

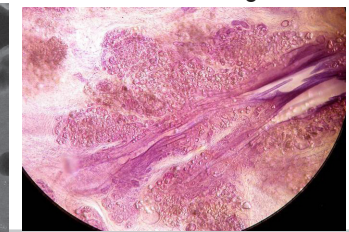

- **Malignant breast diseases originating in the TDLU(s)** and associated with calcifications on the mammogram (Grade 1 and 2): - [Tabar, L.](#), [Newstead, G.](#)



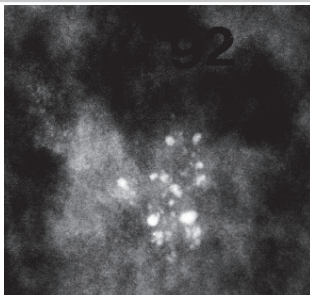

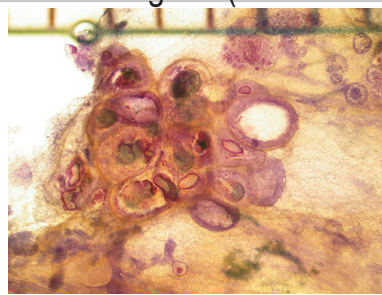

Grade 2 cancer *in situ*: Mammographic / 3-D histologic / MRI correlation of cases with crushed stone-like/pleomorphic calcifications on the mammogram.

5:00 End of the lectures for the day



2014 BREAST SEMINAR SERIES of MEI

Advanced Course on Multimodality Detection and
Diagnosis of Breast Diseases

László Tabár, M.D., F.A.C.R.(Hon)
Professor emeritus of Radiology
Course Director

4th day of the 4-day course

3rd day of the 3-day course

Morning lectures between 8:00 AM and 12:00 PM

8:00 HOW TO FIND THE INVASIVE BREAST CANCER WHEN IT IS STILL SMALL. SCREENING COMBINED WITH AN ANALYTICAL APPROACH FOR THE DIFFERENTIAL DIAGNOSIS OF STELLATE / SPICULATED LESIONS - [Tabar L.](#)

- A systematic method for viewing mammograms. Areas on the mammogram where most breast cancers will be found. Viewing dense breasts. Viewing relatively easy-to-read breasts

PRACTICE IN PERCEPTION OF SUBTLE, NON-CALCIFIED CANCERS

The role of hand-held ultrasound / 3D automated ultrasound / MRI in the detection and workup of the findings. The multimodality approach - [Tabar L.](#), [Newstead G.](#)

- *Malignant stellate lesions*: clinical presentation, histology, mammographic/ MRI/ ultrasound appearance and outcome:
 - **invasive ductal carcinoma**, not otherwise specified (NOS): the most frequently occurring carcinoma. Multimodality case demonstrations
 - **tubular carcinoma**: the stellate tumor with the best outcome
 - sonographic and MRI correlation with the mammogram

**Breaks at 10:00
and
at 11:00 AM**



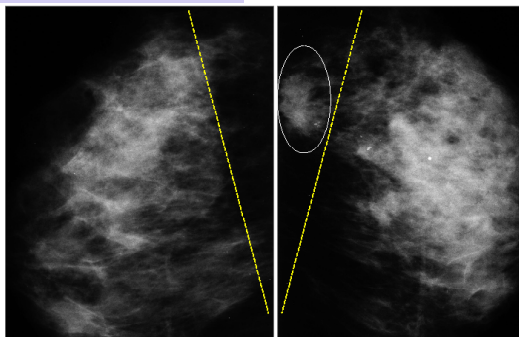

Multifocal invasive and in situ carcinoma
on an area measuring 180X60 mm pN 4/9



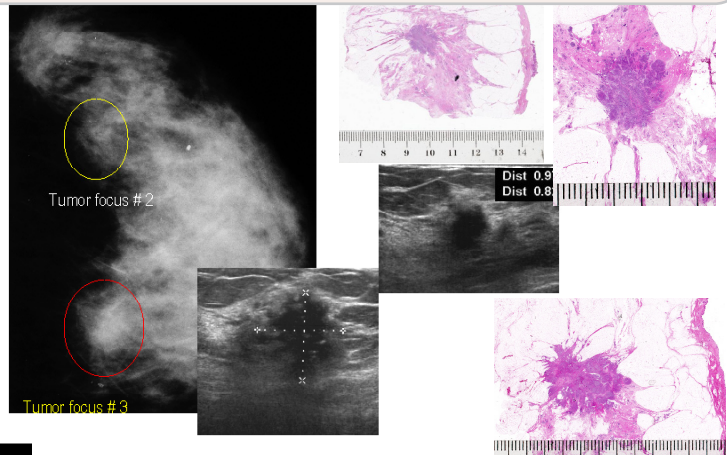

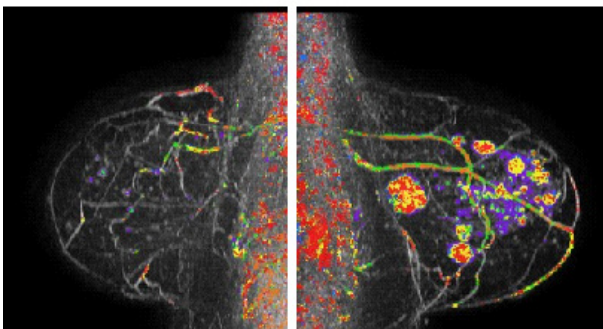

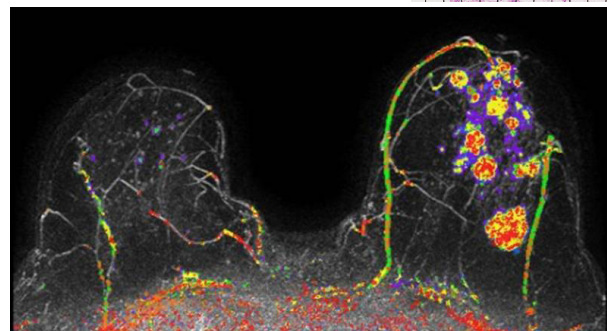

12:00 PM - 1:00 PM Lunch

X



4th day of the 4-day course

3rd day of the 3-day course

Afternoon lectures between 1:00 PM and 4:00 PM

1:00 PRACTICE IN PERCEPTION OF SUBTLE, NON-CALCIFIED CANCERS.

The role of hand-held ultrasound / 3D automated ultrasound / MRI in the detection and workup of the findings. The multimodality approach.- [Tabar L, Nestead, G.](#)

- *Malignant stellate lesions*: clinical presentation, histology, mammographic appearance and outcome:

- **invasive lobular carcinoma**: the most deceptive and frequently missed cancer of the breast. The value of ultrasound and MRI in finding and diagnosis invasive lobular cancer subtypes. Case demonstrations - [Tabar L, Newstead, G.](#)

Breaks at 2:30
and
at 3:30 PM

The principles of MRI guided biopsy - [Newstead, G.](#)



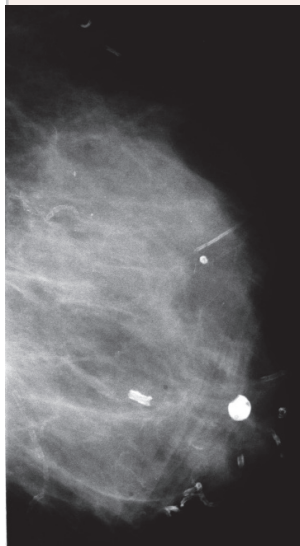

Multimodality
workup of a huge
invasive lobular
carcinoma



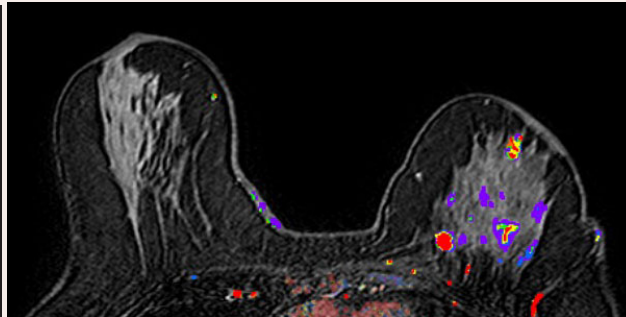

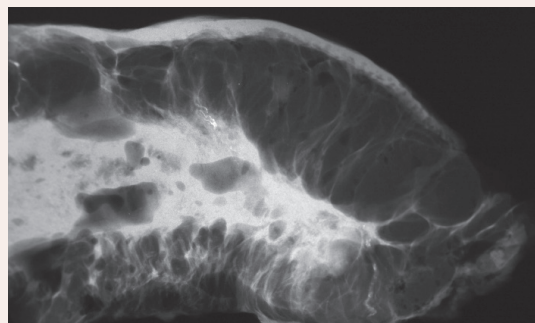

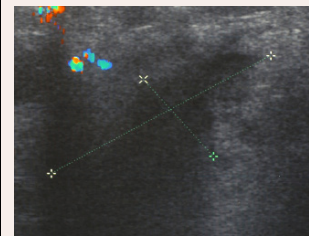

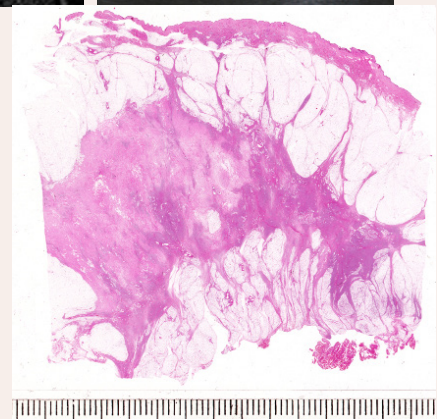

4:00 PM End of the course



2014
BREAST SEMINAR SERIES of MEI

Advanced Course on Multimodality Detection and
Diagnosis of Breast Diseases

László Tabár, M.D., F.A.C.R.(Hon)
Professor emeritus of Radiology
Course Director

For more information and
registration please contact:

Mammography Education, Inc.
4429 E. Spur Drive
CAVE CREEK, AZ 85331, USA

Phone: (480) 419 0227

Fax: (480) 419 0219

e-mail: info@mammographyed.com

Internet: www.mammographyed.com

THE SCHEDULE IS SUBJECT TO CHANGE WITHOUT NOTICE AND DOES NOT REPRESENT A COMMITMENT ON THE PART OF M.E.I.
ALL RIGHTS RESERVED INCLUDING THE RIGHT OF REPRODUCTION IN WHOLE OR IN PART OF ANY FORM.

VISIT US ON THE INTERNET: [HTTP://WWW.MAMMOGRAPHYED.COM](http://WWW.MAMMOGRAPHYED.COM) COPYRIGHT ©



Computer simulation images of the development of Grade 2 *in situ* carcinoma within the TDLU. The lobule becomes gradually distended and deformed. Calcifications are formed within the necrotic debris and are seen on the mammogram as **crushed stone-like calcifications**.



2014
BREAST SEMINAR SERIES of MEI
Advanced Course on Multimodality Detection and
Diagnosis of Breast Diseases

László Tabár, M.D., F.A.C.R.(Hon)
Professor emeritus of Radiology
Course Director

Breast Cancer Early Detection with Mammography

Casting Type Calcifications: Sign of
a Subtype with Deceptive Features

László Tabár
Tibor Tot
Peter B. Dean

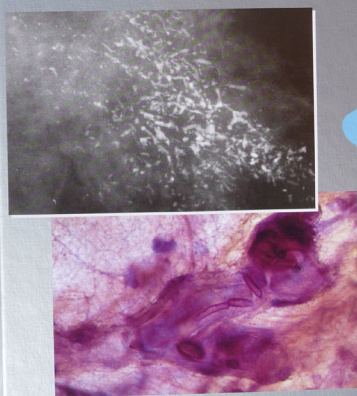

Thieme

Breast Cancer Early Detection with Mammography

Crushed Stone-like Calcifications:
The Most Frequent Malignant Type

László Tabár
Tibor Tot
Peter B. Dean



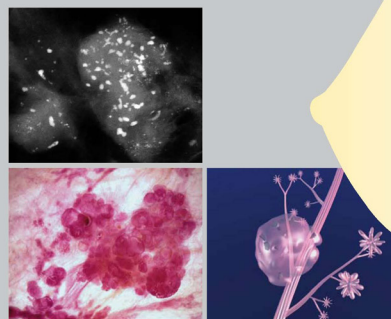

Thieme

www.thieme.com

Breast Cancer The Art and Science of Early Detection with Mammography

László Tabár
Tibor Tot
Peter B. Dean



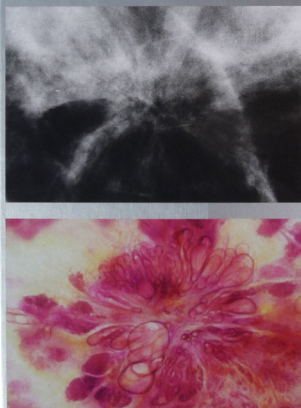

Immunohistochemistry,
Immunocytochemistry,
and Cytopathologic Correlation

Thieme

Teaching Atlas of Mammography

László Tabár
Peter B. Dean

With the contribution of Tibor Tot
4th edition



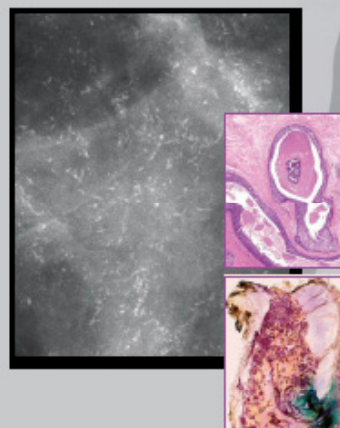

Thieme

2014 BREAST SEMINAR SERIES

Multimodality Approach to Detection and Diagnosis
of Early Breast Cancer, Tomosynthesis included

László Tabár, M.D.,
F.A.C.R.(Hon)
Professor emeritus of Radiology
Course Director

László Tabár, MD
Tibor Tot, MD, Peter B. Dean, MD



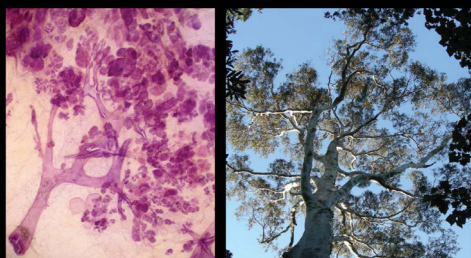

Understanding the Breast in Health and Disease



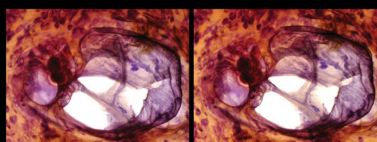

In 3D



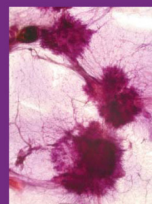

Multifocal breast cancer



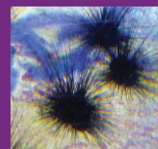

Sea urchins

In 3D



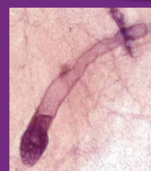

In situ ductal carcinoma

Banana flower

The basic structural elements of the female breasts are illustrated here in true 3-dimensional (3D) images and described in this Volume I by three breast cancer experts with decades of experience in the diagnosis of breast diseases. These images provide the best way to understand the great variability of the normal breast structure and the changes brought about by benign and malignant diseases.

www.amazon.com

László Tabár, MD,
Tibor Tot, MD, Peter B. Dean, MD,
Miklós Tarján, MD



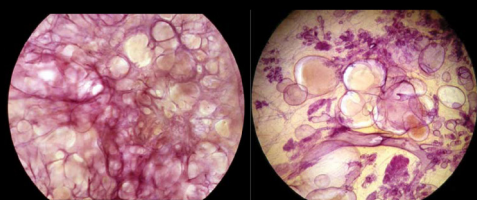

cysts in a prostate

breast cysts

Prostate and Breast: Brother and Sister Organs



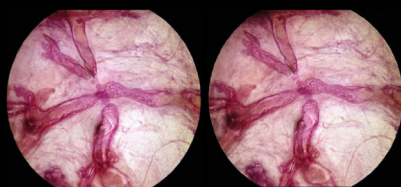

In 3D



Prostate calcifications



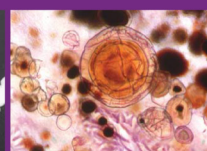

Laminated calcifications
in the prostate



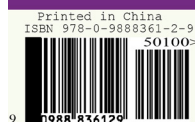

In 3D



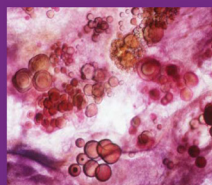

Laminated calcifications in
the breast



Rowan berries

Even as the risk of getting prostate and breast cancer is rising, early detection through screening and treatment in an early stage are significantly lowering the risk of dying from these diseases. This series of 3D books aims to empower both men and women with knowledge about their health. Although all of us are at risk of developing cancer or less serious problems in one or the other of these two organs, education will help us seek the benefits provided by modern health care and expect excellence from health care providers.